RADIAL NERVE

Posterior cord
C5-T1



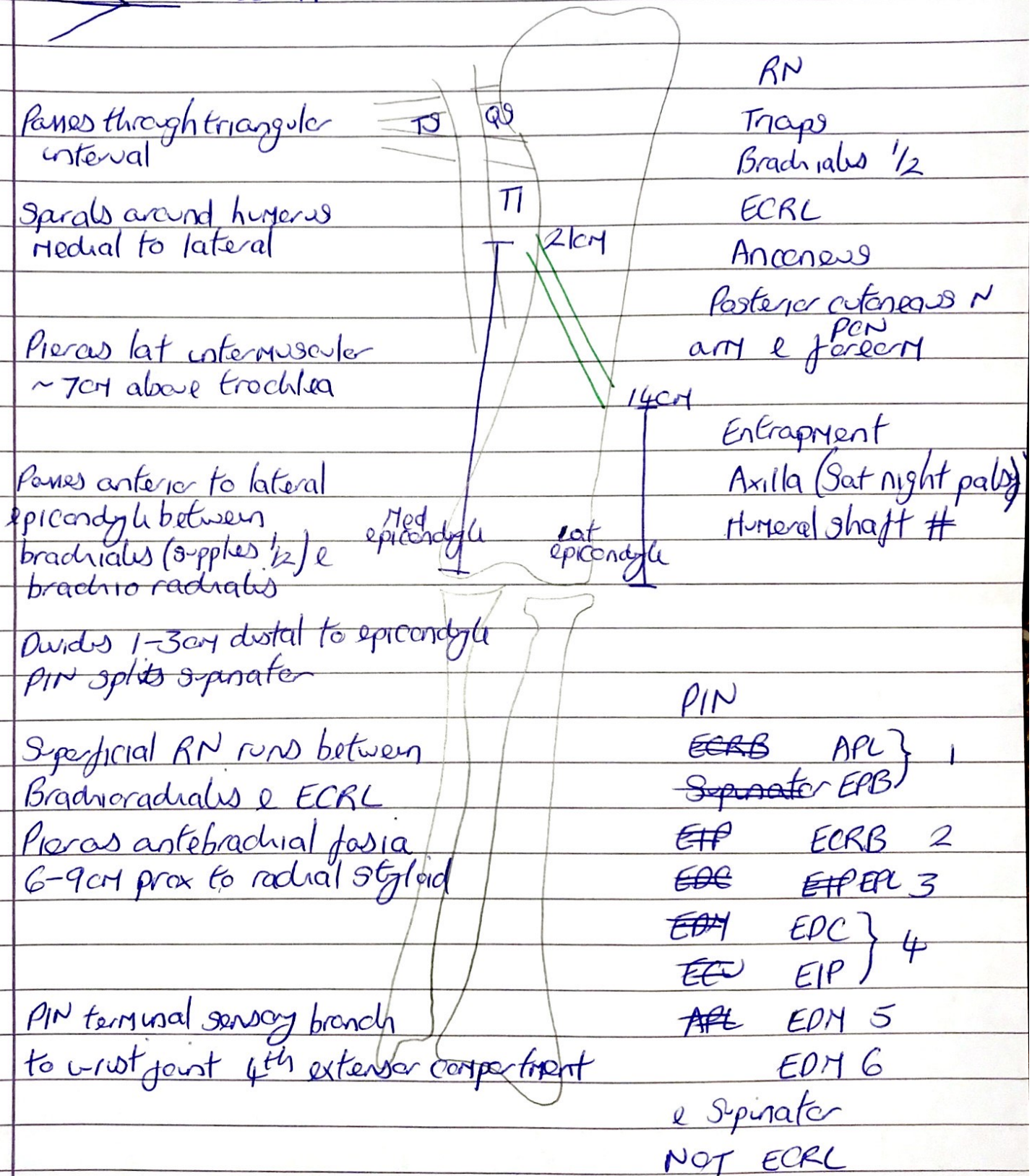

Radial tunnel syndrome = Pain syndrome No motor or sensory deficit

- ① Thickened fascia at radiocapitellar joint
- ② Recurrent leash of Henry
- ③ ECRB edge
- ④ Arcade of Frohse (proximal edge of supinator)
- ⑤ Distal edge of supinator