DUPUYTREN'S



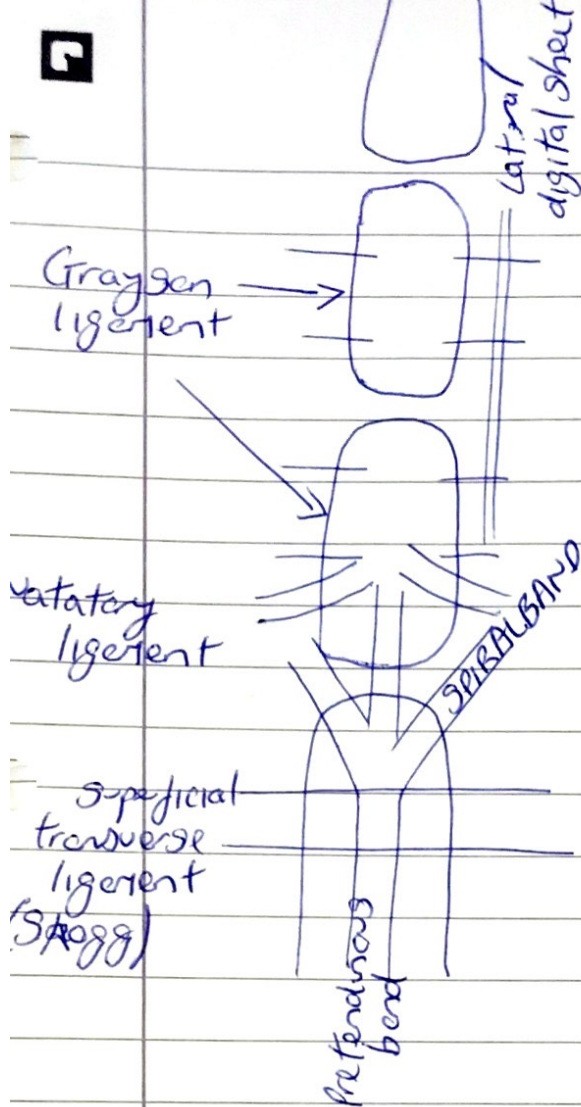

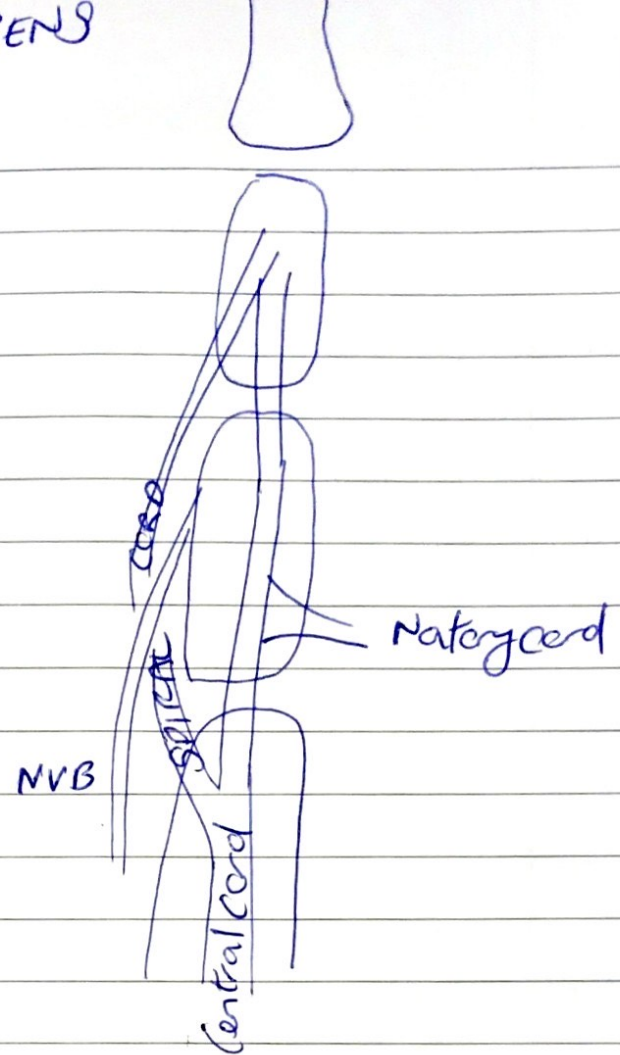

- Spral cord =
1. Pretendinous band
 2. Spral band
 3. Lateral digital sheet
 4. Grayson ligament

Diathesis

Young < 50 yrs

Bilateral

FHx

Corrod's pool

Byronie's disease

Cedderhose disease

ectopic

Indications MCPjt > 30° PIPjt > 15°